Original Article, Cardiology

Myocardial Viability Assessment: Role of Dobutamine Echocardiograohy and Tetrofosmin Gated SPECT Zaher, A^{*}. El-Bedweihy, M^{*}. Amin, A^{**}. Salama, S^{***}

*Nuclear Medicine department, National Cancer Institute and Kasr El-Aini ** ^{Cairo} University & Cardiology Department ^{***} Kasr El-Aini Cairo University

ABSTRACT:

Objective: Myocardial viability assessment is an essential step to identify may improve patients who after revascularization. The aim of this study is evaluation of dobutamine echocardiography and Tc-99m tetrofosmin gated SPECT in the assessment of myocardial viability compared to the current gold standard; thallium-201 gated SPECT. Patients and Methods: This prospective study included 35 consecutive patients with asynergy or low ejection fraction (EF) <50% on resting echocardiography. The myocardial viability of all patients was tested with three techniques; Dobutamine Echocardiography, Tetrofosmin SPECT the gold and standard; 201-Tl SPECT (restredistribution study).

Results: The mean age of the studied group was 53.4 ± 9.1 years. (1 female and 34 males) Dobutamine Echo identified 156 viable segments. Its Sensitivity and specificity were 30.1% and 83.5%, respectively. ^{99m}Tc-tetrofosmin gated SPECT detected 484 viable segments.

Sensitivity and specificity were 96.6% and 94.9, respectively. There was no agreement between dobutamine echo and 201 Tl SPECT (*kappa* = 0.057) or ^{99m}Tc-tetrofosmin gated SPECT (kappa = 0.055). Tetrofosmin SPECT and 201-T1 SPECT showed outstanding agreement in assessment of myocardial viability (kappa = 0.890). Echomeasured EF was significantly higher than EF estimated by Tetrofosmin SPECT (p = 0.01) and ²⁰¹Tl SPECT (p =0.02). The latter two methods were not significantly different in estimation of EF(p = 1.000).

Conclusion: For evaluation of myocardial viability, dobutamine echocardiography is a good positive test; ^{99m}Tc tetrofosmin is a better sensitive marker of myocardial viability compared to ²⁰¹Tl SPECT. We recommend starting with dobutamine echo (no radiation exposure) with PPV of 90% to detect For negative dobutamine viability. results we can proceed to ^{99m}Tcsestamibi or tetrofosmin SPECT with 97% sensitivity.

Corresponding. Author: Zaher,A

Email:drahmedzaher@gmail.com

INTRODUCTION:

Myocardial contractile abnormalities may be reversible after acute myocardial infarction spontaneously or following coronary revascularization. It has been that post-ischemia, proposed the myocardium can be either stunned or hibernating^[1,2]. Stunning refers to contractile abnormalities with preserved non-infarcted blood supply of myocardium presenting what is called perfusion-contraction mismatch^[3]. Hibernation is characterized by dysfunctional hypoperfused myocardium that demonstrates contractile recovery Further following revascularization. ischemia leads to myocardial scarring with irreversible function ^[4].

Assessment of myocardial viability is a vital step in the evaluation of patients with ischemic heart disease for assessment of prognosis as well as response to coronary revascularization either by PTCA or surgery. Numerous noninvasive imaging procedures have described been to detect viable dysfunctional myocardium having the potential of functional recovery. Testing viability is no more an asset in patients' evaluation; it became an integral part of clinical practice Several techniques are available for this purpose including radionuclide imaging, echocardiography, and positron emission tomography [5, 6].

The presence of inotropic reserve is a characteristic feature of viable myocardium which became the basis of contractile response to pharmacological stress with dobutamine as a valuable diagnostic tool^[7,8]. The test has high specificity, but lacks reasonable sensitivity.

Some myocardial segments show functional recovery after revascularization without demonstration of contractile reserve^[9].

Perfusion imaging is а functional diagnostic tool that uses perfusion radiotracers and single-photon emission tomography (SPECT) or computed positron emission tomography (PET). The application of electrocardiographic gating to SPECT and PET allows simultaneous determination of perfusion and function in а single study. Theoretical basis of radionuclide imaging is that tracer uptake by myocytes with intact cellular and mitochondrial membranes reflects viability.^[10]

Thallium-201 (²⁰¹Tl) is a radionuclide tracer that assesses myocardial perfusion and myocyte cell membrane integrity. It is actively transported by intact cell membranes of hibernating myocytes. Bax and coworkers reported sensitivity of 86% and specificity of 59% for thallium imaging in predicting functional improvement following revascularization .^[11,12]

 (^{99m}Tc) technetium-99m Quantitative sestamibi single-photon emission computed tomography (SPECT) is also a reliable method for the detection of myocardial viability. Contrary to ²⁰¹Tl, ^{99m}Tc tetrofosmin is similar to ^{99m}Tc sestamibi in evaluation of myocardial viability. It is easier to prepare as it does not need boiling. Tc-99m sestamibi and Tc-99m Tetrofosmin are readily available in kit form at all nuclear medicine departments. this make their use for myocardial perfusion and viability

detection more convenient than thallium and ready to use 7 days a week. Both sestamibi and tetrofosmin were reported to correlate well with 201 Tl and dobutamine echocardiography in the assessment of myocardial viability ^[14,15]. In the current study, we evaluated dobutamine echocardiography and gated with Tc-99m tetrofosmin SPECT (myoview) in comparison to thalliumgated SPECT(rest-redistribution 201 study), being the current gold standard, in the assessment of myocardial viability.

PATIENTS AND METHODS

Study Population: This is a prospective comparative study that included 35 consecutive patients, referred from the cardiology department, for evaluation of myocardial viability after myocardial infarction, between August 2010 and March 2012. Patients were enrolled according to two inclusion criteria; asynergy (hypokinesis, akinesis. or dyskinesis) on resting echocardiography and low ejection fraction (EF) < 50%. Patients with any evidence of current angina and risk to do dobutamine ECHO were excluded.

The myocardial viability of all with patients was tested three techniques; Dobutamine Echocardiography, Tetrofosmin SPECT and 201-Tl SPECT. We considered 201-Tl SPECT (rest-redistribution study) as the gold the assessment standard for of myocardial viability. We compared the results of dobutamine ECHO and Tetrofosmin SPECT with 201-Tl SPECT to estimate the sensitivity of both techniques in the assessment of myocardial viability.

Resting Tetrofosmin SPECT Protocol

All patients were given sublingual nitrates (GTN), 10 mg, followed 20 minutes later by IV injection of 600 MBq Tc-99m tetrofosmin. SPECT study was done after 60 min. The beneficial effects of nitrates are an increase in coronary flow reserve and decreased myocardial oxygen demand. The former effect is the desired one to increase tracer delivery to ischaemic myocardium, **Pavlovic et al**, **2009** ^[35]

SPECT Acquisition and Processing: SPECT images were acquired using a rotating dual-head gamma camera with the detectors mounted at right angle and fitted with high-resolution collimators. The image acquisition variables included a 140-keV photopeak with a 20% energy window, 64 projections at 40 second per projection over 180 degrees (90per detector) and a matrix size of 64 x 64. Acquisitions were gated for 8 frames per cardiac cycle. The 8-interval projection datasets were reconstructed with filtered back projection and no attenuation correction. Images were displayed in the standard short axis, horizontal and vertical for qualitative long axes interpretation. LVEF was automatically calculated (Moore et al., 1990)^{[16].}

201-TI SPECT Protocol (restredistribution study):

The standard protocol for rest (15 min)-redistribution (3 hours) SPECT studies was done after IV injection of 111-185 MBq 201-Tl with IV re-injection of 37 MBq 201-Tl before the redistribution image (**Bax et al., 1996**)^[17].

SPECT Image Interpretation: For the analysis of wall motion, the left ventricle was divided into 18 segments. These

segments included the apex, anterior (apical, mid and basal segments), inferior (apical, mid and basal segment), lateral (apical, mid and basal segments), inferoseptal (apical, mid and basal segments), anteroseptal (apical, mid and basal segments) and finally the posterior (inferolateral; mid and basal segments) (Sinusaset al., 1989)^[18].

The gated image sets were readindependently by 2 expert observers unaware of patients' condition. Wall motion was assessed visually and quantified using the QGS program by using a 5-point scoring system; 0: normal, 1: mild hypokinesia, 2: moderate hypokinesia, 3: severe hypokinesia, 4: akinesia, 5: dyskinesia.Weconsidered grades from 0 to 3 to reflect the presence of viable myocardium and grades 4 and 5 to reflect non-viable myocardium.

Segmental perfusion was assessed using the count density by using the QPS program using 2-point scoring system; 1: normal viable myocardium (> 50% of the count density) and 2: non-viable (< 50% of the count density).

Dobutamine Echocardiography Protocol Dobutamine echocardiography was performed using a standard protocol (**Ostojic, 1994**)^[19] .First, resting echocardiography was performed with the patient lying in the left lateral recumbent position.

Echocardiographic imaging was then performed after intravenous infusion of dobutamine, starting at a dose of 5 microgram/kg/min, which was increased every 3 min to 7.5 and10 microgram /kg/min. Images were obtained in the standard para-sternal long-axis and shortaxis views, with particular attention for determining regional function. During dobutamine infusion, the 12-lead ECG and blood pressure were monitored. The test was ended prematurely if the heart rate reached 85% of the predicted maximum or if any of the following developed: severe angina, a systolic blood pressure < 85 or >180 mmHg, more than 2 mm of ST depression in more than 2 contagious leads, or significant arrhythmia (16 beats of supraventricular tachycardia or > 3 beats of ventricular tachycardia) (Pierard et **al., 1990**)^[20]. All studies were performed on a Sonos 1500 ultrasound system (Agilent Technologies, Palo Alto, CA) equipped with a 2.5 -MHz transducer.

Echocardiographic Image Processing and Analysis:

For the analysis of wall motion, the left ventricle was divided into 16 segments as anterior (apical, mid and basal segments), inferior (apical, mid and basal segment), lateral (apical, mid and basal segments), inferoseptal (apical, mid and basal segments), anteroseptal (mid and basal segments) and finally the posterior (inferolateral (mid and basal segments). Echo could not assess 2 segments (apex itself and apical anteroseptal) that were assessed by SPECT, so the end result in ECHO is to assess the 16 segments as mentioned before (La Canna, 1994)^[21]. echocardiographic dobutamine The studies were interpreted randomly using all 7 digital images for each view displayed on 2 monitors placed side by side to allow simultaneous review of all stages of the test. All studies were read by a single experienced investigator who was unaware of the clinical information. All the results were revised again by another blind operator who revised the

21

22

radionuclide information, and the results of resting echocardiography. A wall motion score was assigned to each of the 16 segments for every stage of the test.

Statistical Methods:

Data was analyzed using IBM SPSS

Advanced Statistics version 20.0 (SPSS Inc., Chicago, IL). Numerical data were expressed mean and standard as deviation or median and range as appropriate. Oualitative data were expressed as frequency and percentage. Kendall rank correlation coefficient (Kendall's tau (τ) coefficient) was used to measure the association between two methods for assessment of wall motion as ordinal data. Kappa test was used for inter-rater analysis of two tests assessing myocardial viability as nominal data.

RESULTS:

The studied sample included one female and 34 males (97.1%) with a mean age 53.4 ± 9.1 years, ranging from 32 to 72 years. Table 1 shows the risk factor profile of the study cohort. All patients have within normal values of hemoglobin, renal function tests and fasting blood sugar.

Table 1: Associated morbidity and history of the study population

| | Frequency | Percentage |
|--------------------------------|-----------|------------|
| Diabetes Mellitus | 17 | 48.6 |
| Hypertension | 28 | 80.0 |
| Hyperlipidemia | 17 | 48.6 |
| Current Smoker | 20 | 57.1 |
| Previous myocardial infarction | 32 | 91.4 |
| History of stenting | 7 | 20 |
| History of CABG | 2 | 5.7 |

We compared the grade of each myocardial segment studied in the dobutamine ECHO and Tetrofosmin SPECT with the same segment in 201-Tl SPECT to detect which of the two (Dobutamine echo techniques vs. Tetrofosmin SPECT) is more sensitive in the assessment of myocardial viability in comparison to 201-Tl SPECT (restredistribution study); the current gold standard technique in the assessment of viability.

With Dobutamine Echo, 156 segments of the 560 studied segments (27.9%) showed

improvement of wall motion denoting viability.On the other hand, 99m Tctetrofosmin gated SPECT detected 484 viable segments (76.8%) and ²⁰¹Tl SPECT detected 494 viable segments (78.4%) . Table 2 shows the agreement between the three techniques. There was no agreement 201 Tl between dobutamine echo and ^{99m}Tc-SPECT (kappa = 0.057)or tetrofosmin gated SPECT (kappa =0.055). However, Tetrofosmin SPECT and 201-Tl SPECT showed outstanding agreement in assessment of myocardial viability (kappa = 0.890) (Fig 1, Table2).

23

| tetrorosinin gatea s | I Le I III III yoeararar | ridening testing | |
|----------------------|--------------------------|---------------------|-------|
| | Thallium | konno | |
| | Viable Segments | Non-viable Segments | kappa |
| Dobutamine Echo | | | |
| Viable Segments | 141 (30.1%) | 15 (16.5%) | 0.057 |
| Non-viable Segments | 328 (69.9%) | 76 (83.5%) | |
| | Thallium-201 SPECT | | |
| | Viable Segments | Non-viable Segments | |
| Tetrofosmin SPECT | | | |
| Viable Segments | 477 (96.6%) | 7 (5.1%) | 0.890 |
| Non-viable Segments | 17 (3.4%) | 129 (94.9%) | |
| <u> </u> | Tetrofos | | |
| | Viable Segments | Non-viable Segments | |
| Dobutamine Echo | | - | |
| Viable Segments | 138 (30.0%) | 18 (18.0%) | 0.055 |
| Non-viable Segments | 322 (70.0%) | 82 (82.0%) | |

Table 2: Agreement between dobutamine echo and ²⁰¹Tl SPECT or ^{99m}Tc – tetrofosmin gated SPECT in myocardial viability testing

Table 3 shows the diagnostic reliabilityofTetrofosminSPECTandDobutamineEchocomparedtothegoldstandard;²⁰¹TlSPECT.PerfusiontestwithTetrofosminSPECThighestsensitivity,96.6%andspecificity94.9%.

Its overall accuracy was 92.6%.On the other hand, Dobutamine echo was not sensitive in assessment of myocardial viability 30,1 %, but it has a rather good specificity (83.5%) and accuracy of (38.8%). (Fig 2a,b,c)

Table 3: Sensitivity, specificity, PPV and NPV for Tetrofosmin SPECT andDobutamine Echo for detection of myocardial viability

| | Sensitivity | Specificity | PPV | NPV | Accuracy |
|-------------------|-------------|-------------|-------|-------|----------|
| Tetrofosmin SPECT | 96.6% | 94.9% | 98.6% | 88.4% | 92.6% |
| Dobutamine Echo | 30.1% | 83.5% | 90.4% | 18.8% | 38.8% |

PPV = positive predictive value, NPV = negative predictive value

| Table 4: Estimated ejection fraction (EF) by dobutamine echo, Tetrofosmin |
|---|
| SPECT and 201-TI SPECT |

| | Mean±SD | p value |
|----------------------|-----------|---------|
| Echo EF | 34.9±12.7 | |
| Tetrofosmin SPECT EF | 29.3±9.4 | 0.010* |
| 201-TI SPECT EF | 29.6±10.0 | 0.020** |

* Echo vs. Tetrofosmin SPECT, ** Echo vs. 201-Tl SPECT

Echo-measured EF was significantly higher than EF estimated by Tetrofosmin SPECT (p=0.01) and ²⁰¹Tl SPECT (p = 0.02). The latter two methods were not significantly different in estimation of EF (p = 1.000), and have an ICC coefficient of 0.894 (95% CI: 0.800-0.945). ICC coefficient of Echo with Tetrofosmin SPECT was 0.558 (95% CI: 0.281-0.750) and with 201-Tl SPECT was 0.550 (95% CI: 0.270-0.744) (Table 4).

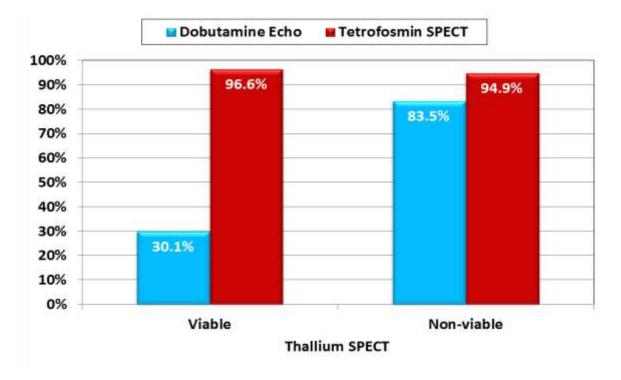

Figure 1: Viability assessment with dobutamine echo and ^{99m}Tc –tetrofosmin gated SPECT relative to ²⁰¹Tl SPECT

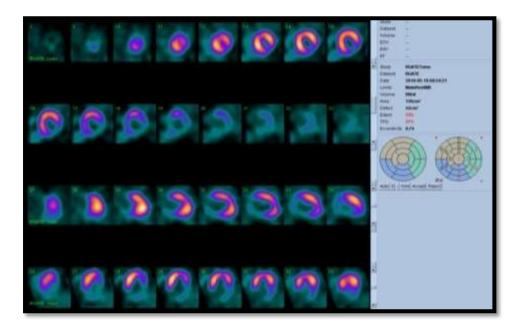

Fig. 2 (A): A 54 Y old male with history of MI. Tc-99m Tetrofosmin viability images revealed mild hypoperfusion (grade 1) of the apical anterior wall & severe hypoperfusion (grade 2) of most of the inferior & inferolateral walls.

24

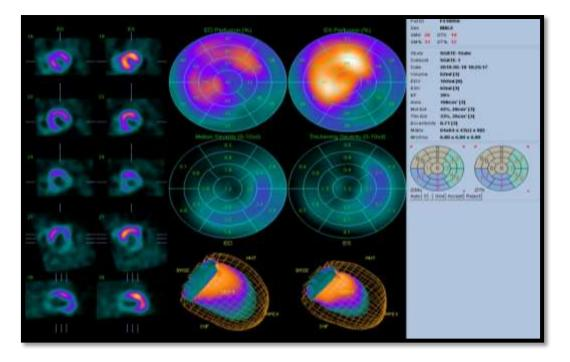

Fig. 2 (B): QGS (wall motion) findings; revealed grade 1 hypokinesia of the apical anterior wall and grade 4 (akinetic) of the inferior & inferolateral walls

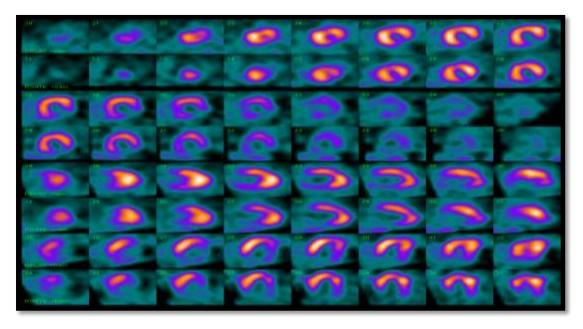

Fig. 2 (**C**): 201-Tl myocardial viability images showing the same findings as Tetrofosmin images. Low dose Dobutamine ECHO revealed Akinesia of the anterior, inferior and inferolateral segments.

DISCUSSION:

This study demonstrates outstanding agreement between Tetrofosmin SPECT and 201 Tl SPECT (*kappa* = 0.890) in the assessment of myocardial viability. Sensitivity and specificity of tetrofosmin were 96.6% and 94.9%. On the other hand, dobutamine Echo did not show agreement with 201 Tl SPECT (kappa = 0.057); Echo sensitivity was 30%, however its specificity was rather good Ejection (83.5%). fraction was significantly underestimated by SPECT studies compared to echo, which is normally expected in cases with dilated LV cavity. Meanwhile there was no difference significant between Tetrofosmin and ²⁰¹Tl SPECT in EF estimation. ICC coefficient of the two methods was 0.894. The primary objective of myocardial viability assessment is to identify patients whom symptoms may improve after revascularization. Recent investigations have shown that patients with viable myocardium will have poor prognosis if not referred for revascularization procedures in contrast to patients with myocardial scarring who do be helped not appear to with revascularization. ²⁰¹Tl SPECT imaging is well established for estimation of myocardial viability. In the current study, we used ²⁰¹Tl SPECT imaging as the gold standard method for evaluation of the role of Dobutamine Echo and Tetrofosmin SPECTin assessment of myocardial viability. We are trying to substitute thallium by 99mTc-labelled agents as the latter are readily available on shelf at every nuclear medicine department, can be injected in higher doses, produce better quality SPECT images and give less radiation dose to the patient compared to

thallium which is not readily available. Tetrofosmin imaging in this study seems comparable to ²⁰¹Tl SPECT with very high agreement and accuracy contrary to Dobutamine Echo which has much less sensitivity and accuracy. In addition tetrofosmin gated SPECT evaluates perfusion and wall motion in the same time with additional automated estimation of LVEF & is not operator dependent. ^{99m}Tc sestamibi is widely used now in the States.^[22] А number United of have shown a higher investigators specificity with ^{99m}Tc sestamibi compared to ²⁰¹Tl.^[23,24] Early studies concluded that ²⁰¹Tl imaging was superior to ^{99m}Tc sestamibi for identifying myocardial viability.^[25] Sestamibi imaging wrongly identified 36% of nonviable myocardial regions compared with thallium.^[26] Ragosta et al.^[27] reported sensitivity for sestamibi of 94% and low specificity of 76%. Other studies, however, found comparable results of Technetium-99m sestamibi and 201Tl in viability assessment.^[28]. In the present study, dobutamine Echo has high specificity (83.5%) and positive predictive value detection in of viable (90.4%)myocardium; it is a well-recognized method for detection of contractile reserve of the myocardium.^[29,30] In a series of patients with recent MI, dobutamine Echo had specificity of 88% in the detection of myocardium capable of late mechanical recovery.^[31] Despite high specificity of dobutamine stress echocardiography, its sensitivity tends to be lower than the other imaging modalities.^[32] In contrast to our study, other studies reported higher accuracy and sensitivity in predicting recovery of dysfunctional myocardium. [33,34]

We can conclude that for evaluation of myocardial viability, dobutamine echocardiography is a good positive test; however, its sensitivity is unacceptably low. On the other hand, ^{99m}Tc tetrofosmin is a sensitive marker of myocardial viability compared to ²⁰¹Tl SPECT. Thus we recommend starting with dobutamine

REFERENCES:

- Braunwald E, Kloner RA. The stunned myocardium: prolonged, postischemic ventricular dysfunction. Circulation;66 (6):1146–9; 1982.
- 2. **Rahimtoola SH.** The hibernating myocardium. Am Heart J; 117 (1):211–21; 1989.
- Ross Jr J. Myocardial perfusion– contraction matching. Implications for coronary heart disease and hibernation. Circulation; 83(3):1076–83; 1991.
- Diamond GA, Forrester JS, deLuz PL, Wyatt HL, Swan HJ. Post-extrasystolic potentiation of ischemic myocardium by atrial stimulation. Am Heart J;95 (2):204–9; 1978.
- 5. Hunt SA, Abraham WT, Chin MH et al (2005) ACC/AHA 2005 guideline update for the diagnosis and management of chronic heart failure in the adult. Circulation 112:e154–e235.
- 6. Swedberg K, Cleland J, Dargie H et al (2005) Guidelines for the diagnosis and treatment of chronic heart failure: executive summary (update 2005): the task force for the diagnosis and treatment of chronic heart failure of the European society of cardiology. Eur Heart J 26:1115–1140.

echo (no radiation exposure) and PPV of 90% to detect viability. For negative dobutamine results we can proceed to ^{99m}Tc-sestamibi or tetrofosmin SPECT that is nearly 97% sensitive for detection of viable myocardial segments and can better assess the apex that is not properly evaluated by dobutamine echo.

- 7. Becker LC, Levine JH, DiPaula AF, Guarnieri T, Aversano T. Reversal of dysfunction in postischemic stunned myocardium by epinephrine and postextrasystolic potentiation. J Am CollCardiol; 7 (3):580–9; 1986.
- 8. BaxJJ, Poldermans D, Elhendy A, Cornel JH, Boersma E, Rambaldi R, Fioretti Roelandt JR. PM. Improvement of left ventricular ejection fraction, heart failure symptoms and prognosis after revascularization patients in with chronic coronary artery disease and myocardium detected viable bv dobutamine stress echocardiography. J Am CollCardiol; 34 (1):163-9; 1999.
- Tomlinson DR, Becher H, Selvanayagam JB. Assessment of myocardial viability: comparison of echocardiography versus cardiac magnetic resonance imaging in the current era. Heart Lung Circ. Jun;17 (3):173-85; 2008.
- Russell RR 3rd, Zaret BL. Nuclear cardiology: present and future. CurrProblCardiol. Sep;31 (9):557-629; 2006.

- 11. Udelson JE, Coleman PS, Metherall J, Pandian NG, Gomez AR, Griffith JL, Shea NL, Oates E, Konstam MA. Predicting recovery of severe regional ventricular dysfunction: comparison of resting scintigraphy with 201T1 and 99m Tcsestamibi. Circulation; 89: 2552–2561; 1994.
- 12. Kauffman GJ, Boyne TS, Watson WH, DD, Beller Smith GA. Comparison thallium-201 of rest imaging and rest technetium-99m sestamibi imaging for assessment of myocardial viability in patients with coronary artery disease and severe left ventricular dysfunction. J Am CollCardiol; 27: 1592-1597; 1996.
- 13. Taillefer R, DePueyEG, Udelson JE, et al: Comparative diagnostic accuracy of Tl-201 and Tc-99m sestamibiSPECT imaging (perfusion and ECG-Gated SPECT) in detecting coronary artery disease in women. J Am CollCardiol 29:69-77; 1997.
- 14. **Matsunari I, Fujino S, Taki J, et al:** Quantitative rest technetium-99m tetrofosmin imaging in predicting functional recovery after revascularization: comparison with rest-redistribution thallium-201. J Am CollCardiol 29: 1226-1233; 1997.
- 15. Gunning MG, Anagnostopoulos C, Knight CJ, et al: Comparison of 201Tl, 99mTc-tetrofosmin, and dobutamine magnetic resonance imaging for identifying hibernating myocardium. Circulation 98:1869-1874;1998.

- Moore CA, Cannon J, Watson DD, et al.,: Thallium 201 kinetics in stunned myocardium characterized by severe post-ischemic systolic Dysfunction. Circulation; 81: 1622; 1990.
- 17. BaxJJ, Cornel JH, Visser FC, et al. Prediction of recovery of myocardial dysfunction after revascularization: comparison of flourine-18 fluorodeoxyglucose/ thallium-201 SPECT, thallium-201 stress-reinjection SPECT and dobutamine echocardiography. J Am Coll Cardiol; 28: 558-564; 1996.
- SinusasA. J., WastonD.D., Cannon J.M., et al.: Effect of ischemia and postischemic dysfunction on myocardial uptake of technetium-99mlabeled methoxyisobutylisonitrile and thallium-201. J. Am. Coll. Cardiol., 14: 1785-1793; 1989.
- Ostojic M, Picano E, Beleslin B, et al. Dipyridamole- dobutamine echocardiography: a novel test for the detection of milder forms of coronary artery disease. J Am Coll Cardiol; 23:1115-1122; 1994.
- 20. Pierard LA, De Landsheere CM, Berthe C, et al. Identification of viable myocardium by echocardiography during dobutamine infusion in patients with myocardial infarction after thrombolytic therapy: comparison with positron emission tomography. J Am Coll Cardiol;15:1021-1031; 1990.

- 21. La Canna G, Gargano G, Colecti G, et al.,: Echocardiographic detection of viable myocardium during low-dose dobutamine infusion in patients with CAD and chronic left ventricular dysfunction. (abstract) Eur Heart J,; 13: 120; 1994.
- 22. **Cohen MC:** A snapshot of nuclear cardiology in the United States. Am SocNuclCardiol Newsletter 5:13; 1998.
- 23. Taillefer R, DePueyEG, Udelson JE, et al: Comparative diagnostic accuracy of Tl-201 and Tc-99m sestamibiSPECT imaging (perfusion and ECG-Gated SPECT) in detecting coronary artery disease in women. J Am CollCardiol 29:69-77; 1997.
- 24. **Miller DD:** The growing flood of technetium-99m myocardial perfusion agents. More water or more mud? Circulation 91:555-558; 1995.
- 25. Cuocolo A, Pace L, Ricciardelli B, et al: Identification of viable myocardium in patients with chronic coronary artery disease: Comparison of thallium-201 scintigraphy with reinjection and technetium-99m methoxyisobutylisonitrile. J Nucl Med 33:505-511; 1992.
- 26. Dilsizian V, Arrighi JA, Diodati JG, Quyyumi AA, Alavi K, Bacharach SL, Marin-Neto JA, Katsiyiannis PT, Bonow RO. Myocardial viability in patients with chronic coronary artery.
- 27. **Ragosta M, Beller GA, Watson DD,** et al. Quantitative planar restredistribution 201Tl imaging in detection of myocardial viability and prediction of improvement in left ventricular function after coronary

bypass surgery in patients with severely depressed left ventricular function. Circulation.; 87:1630–1641; 1993.

- 28. Kauffman GJ, Boyne TS, Watson DD, Smith WH, Beller GA. Comparison of rest thallium-201 imaging and rest technetium-99m sestamibi imaging for assessment of myocardial viability in patients with coronary artery disease and severe left ventricular dysfunction. J Am CollCardiol. Jun; 27 (7):1592-7; 1996.
- 29. Perrone-Filardi P, Pace L, Prastaro M, Squame F, Betocchi S, Soricelli A, Piscione F, Indolfi C, Crisci T, Salvatore Μ, Chiariello M. Assessment of myocardial viability in patients with chronic coronary artery disease. Rest-4-hour-24-hour 201Tl tomography dobutamine versus echocardiography. Circulation; 94:2712-2719; 1996.
- 30. Cigarroa CG, de Filippi CR, Brickner ME, Alvarez LG, Wait MA, Grayburn PA. Dobutamine stress echocardiography identifies hibernating myocardium and predicts recovery of left ventricular function after coronary revascularization. Circulation;88:430–436; 1993.
- 31. Anselmi M, Golia G, Maines M, Marino P, Goj C, Turri M, Cavaggioni M, Braggio P, Giorgetti PG, Zardini P. Comparison between low-dose dobutamine echocardiography and thallium-201 scintigraphy in the detection of myocardial viability in patients with recent myocardial infarction. Int J Cardiol. May 31;73 (3): 213-23; 2000.

- 32. Shabana A, El-Menyar A. Myocardial viability: what we knew and what is new. Cardiol Res Pract. 2012:607486; 2012.
- 33. Haque T, Furukawa T, Takahashi M, Kinoshita M. Identification of hibernating myocardium by dobutamine stress echocardiography: comparison with thallium-201 reinjection imaging. Am Heart J. Sep;130 (3 Pt 1):553-63; 1995
- 34. Perrone-Filardi P, Pace L, Prastaro M, Squame F, Betocchi S, Soricelli A, Piscione F, Indolfi C, Crisci T, Salvatore M, Chiariello M. Assessment of myocardial viability in patients with chronic coronary artery

disease. Rest-4-hour-24-hour 201Tl tomography versus dobutamine echocardiography. Circulation. Dec 1; 94 (11): 2712-9; 1996.

35. Pavlovic, Smiljana V.a; Sobic-Saranovic, Dragana P.a; Beleslin, Branko D.b; Ostojic, Miodrag C.b; Nedeljkovic, Milan A.b; Giga, Vojislav L.b; Petrasinovic, Zorica R.b; Artiko, Vera M.a; Todorovic-Tirnanic, Mila V.a; Obradovic, Vladimir B.a. : One-year follow-up of myocardial perfusion and function evaluated by gated SPECT MIBI in patients with infarction earlier myocardial and occlusion. chronic total Nuclear Medicine Communications: January -Volume 30 - Issue 1 - pp 68-75; 2009.